DEPARTMENT OF ORAL SURGERY

Sr. no	OPD No	Diagnosis	Radiographic findings	photographs	Treatment done
1	35862	Left condylar fracture Left parasymphysis fracture	Fracture line extending from between 33 and 34 Left subcondylar fracture	      	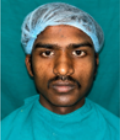 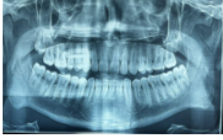 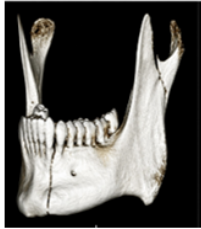 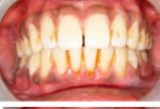 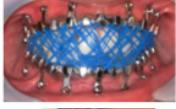 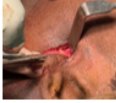 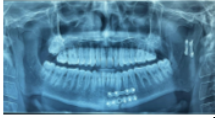 ORIF DONE UNDER GA
2	50732	RIGHT PARASYMPHYSIS LEFT RAMUS FRACTURE	FRACTURE LINE EXTENDING FROM SIGMOID NOTCH EXTENDING UPTILL MID OF RAMUS	PRE OPERATIVE PHOTOGRAPHS    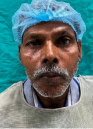 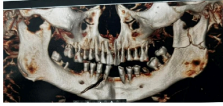 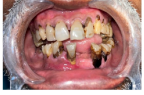 INTRA OPERATIVE PHOTOGRAPHS       POST OPERATIVE PHOTOGRAPHS 	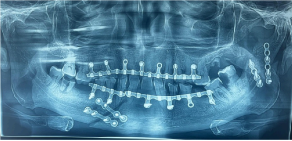 ORIF DONE UNDER GA
3	29619	OKC OF LEFT MANDIBLE	RADIOLOUCY WRT TO 35 36 37	Pre-operative    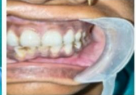 Intra operative  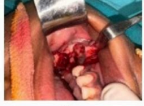 Post - operative 	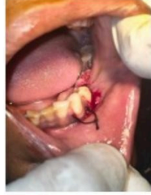 CYSTIC ENUCLEATION